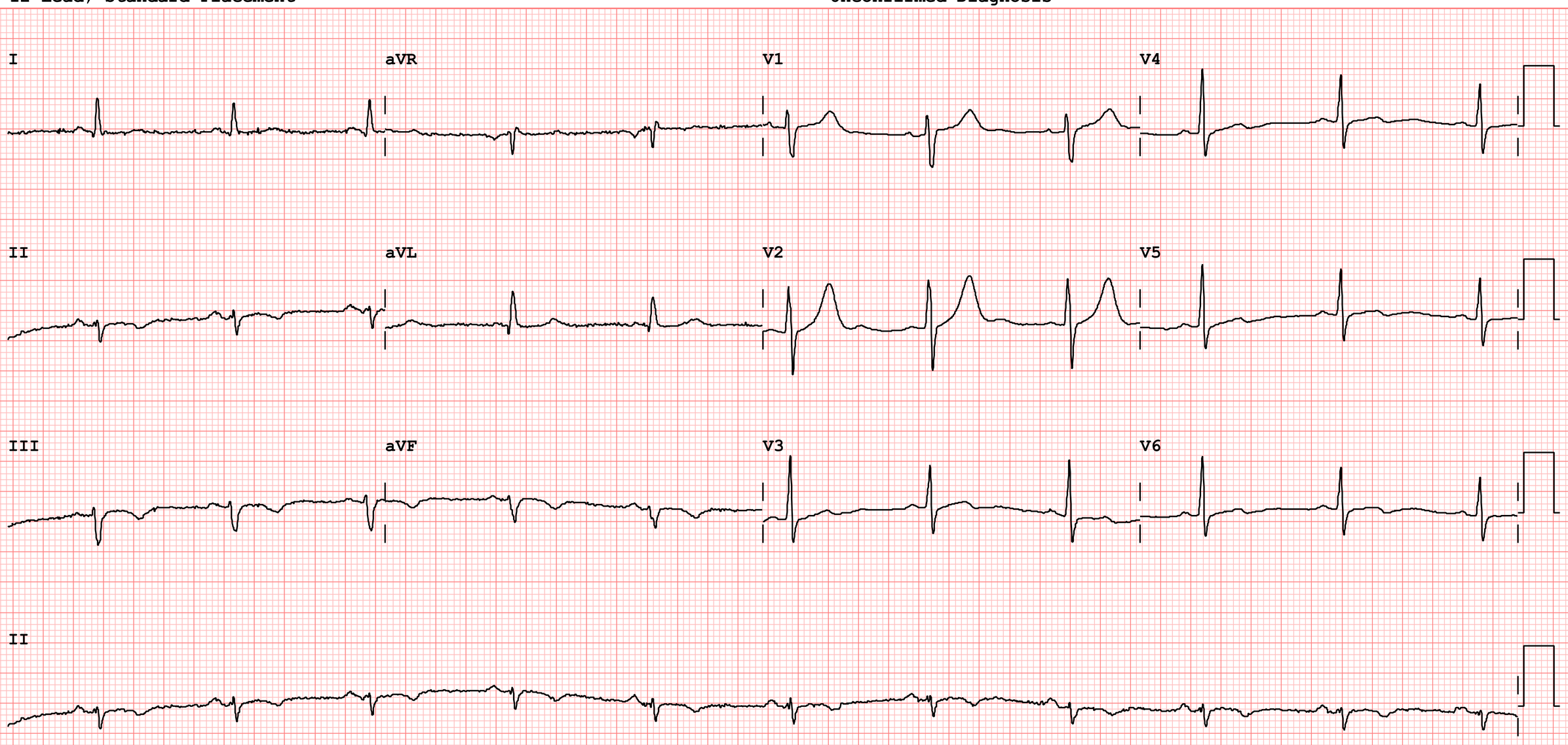
KONUKATI BHEEMAIAH 12/12/2024 11:36:50

65 Years Male SRINIVASA HEART CENTRE,HNK,WGL.

Rate	66	. SINUS RHYTHM.....normal P axis, V-rate 50- 99
RR	909	. LEFT ANTERIOR FASCICULAR BLOCK.....axis(240,-40), init forces inf
PR	140	. ABNORMAL R-WAVE PROGRESSION, EARLY TRANSITION.....QRS area>0 in V2
QRSD	101	. NONSPECIFIC T ABNORMALITIES, INFERIOR LEADS.....T <-0.10mV, II III aVF
QT	438	
QTcB	459	
QTcF	452	
--AXIS--		
P	56	
QRS	-49	
T	-67	

- ABNORMAL ECG -

12 Lead; Standard Placement Unconfirmed Diagnosis



Device: Speed: 25 mm/sec Limb: 10 mm/mV Chest: 10.0 mm/mV F 60~ 0.15-150 Hz 100B CL P?